

ZB MED - Informationszentrum Lebenswissenschaften

Beitrag zur Klinik und Histopathologie der gutartigen Hautepitheliome

Frieboes, Walther

Berlin, 1912

ZB MED - Informationszentrum Lebenswissenschaften

Shelf Mark: Ui VI 1784

[Taf. I - Taf. X.]

[urn:nbn:de:hbz:38m:1-124140](https://nbn-resolving.org/urn:nbn:de:hbz:38m:1-124140)

Fig. 1.



Fig. 2.





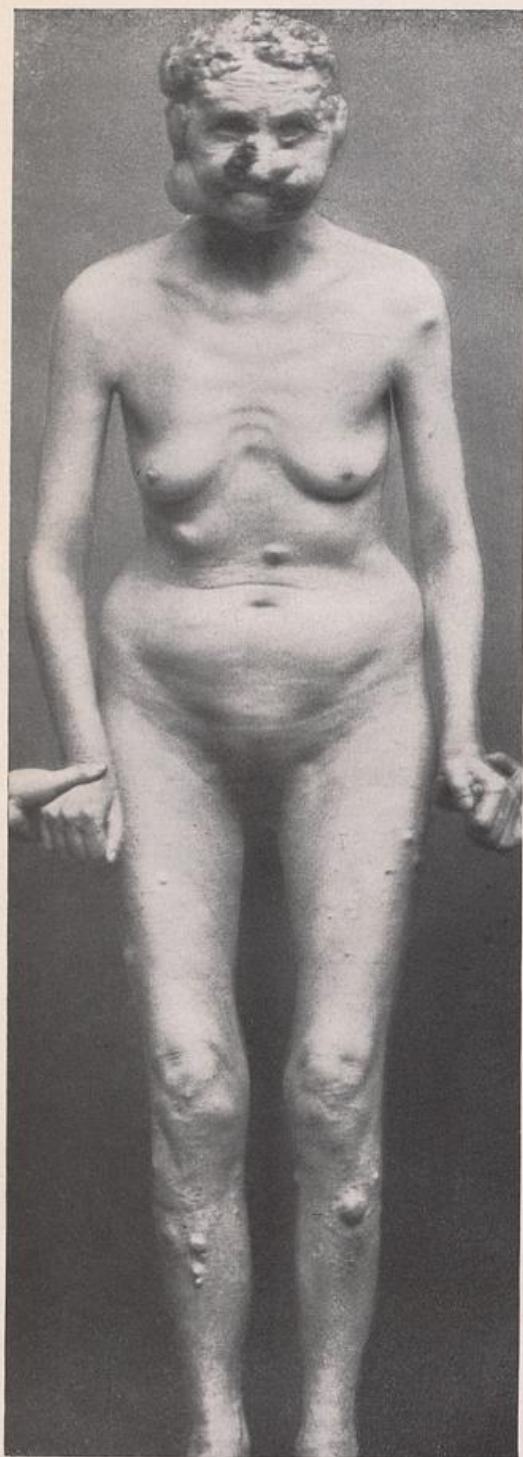

Fig. 3.

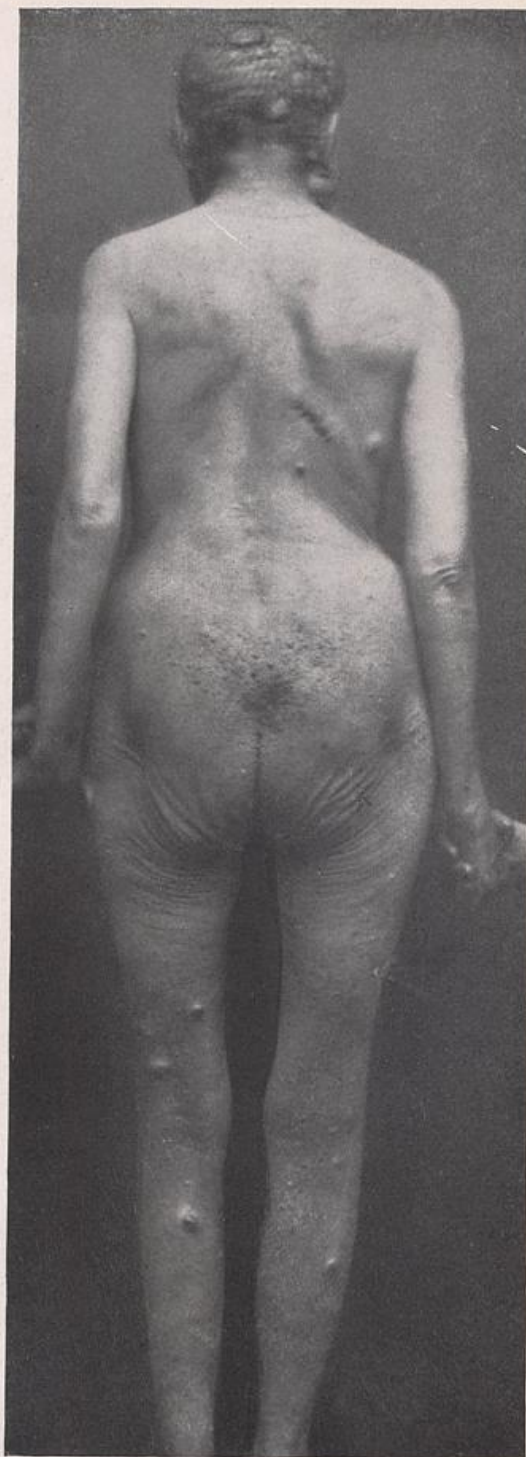

Fig. 4.



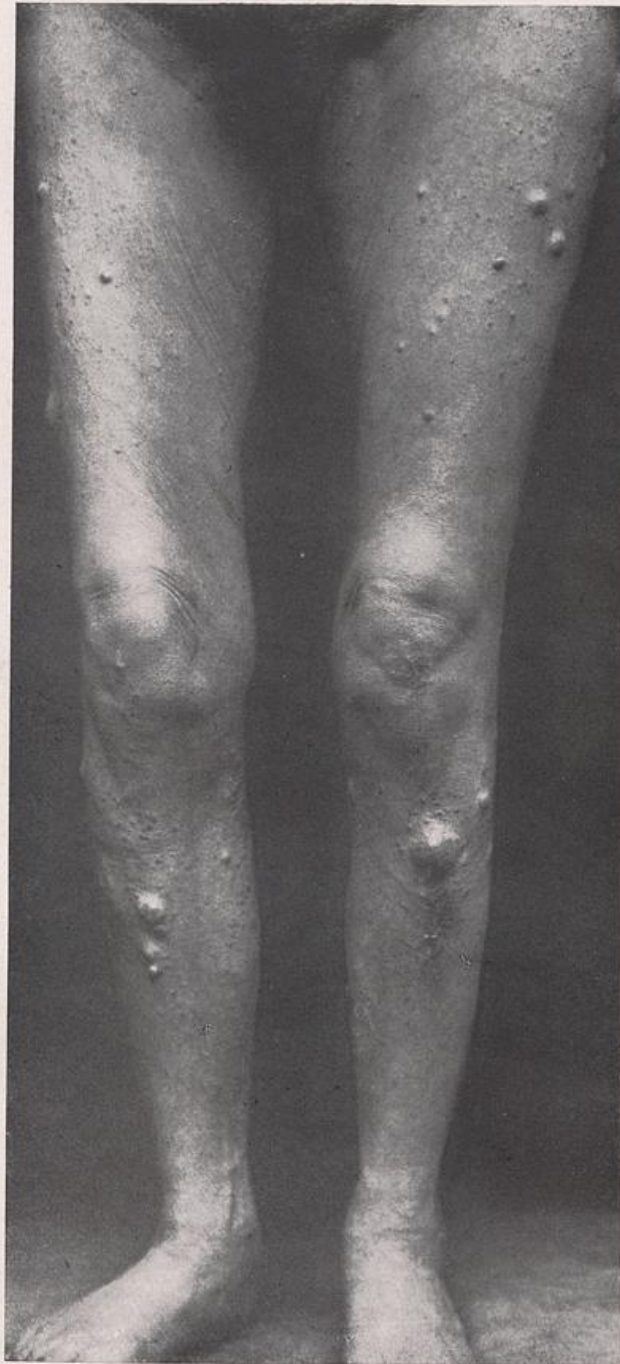

Fig. 5.





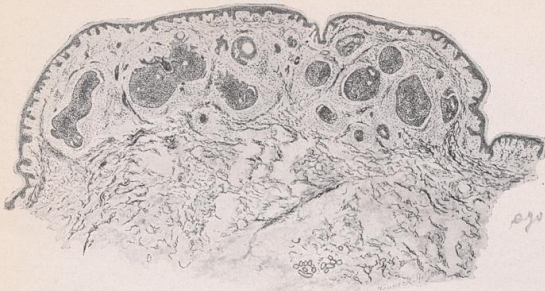

Fig. 6.



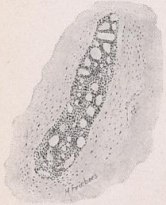

Fig. 7.



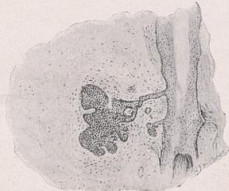

Fig. 9.



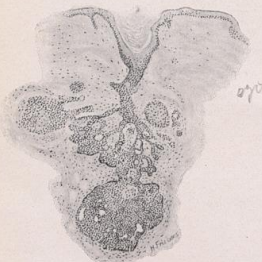

Fig. 8.



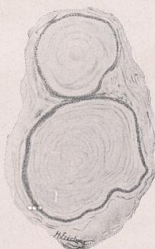

Fig. 10.

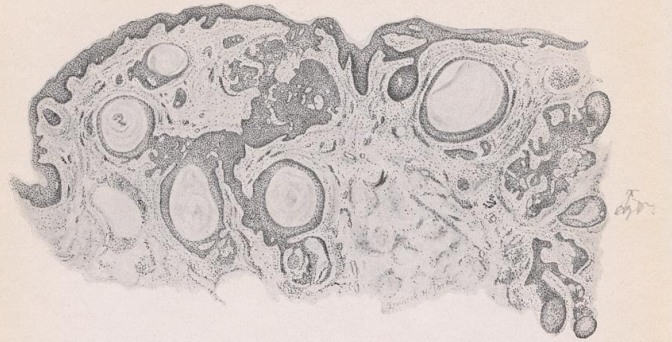

Fig. 11.



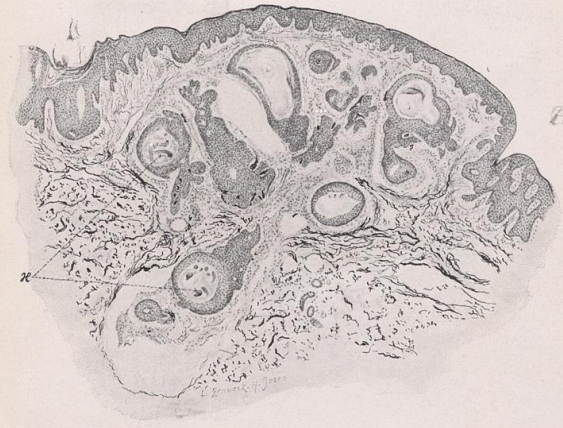

Fig. 12.



PLATE

PLATE

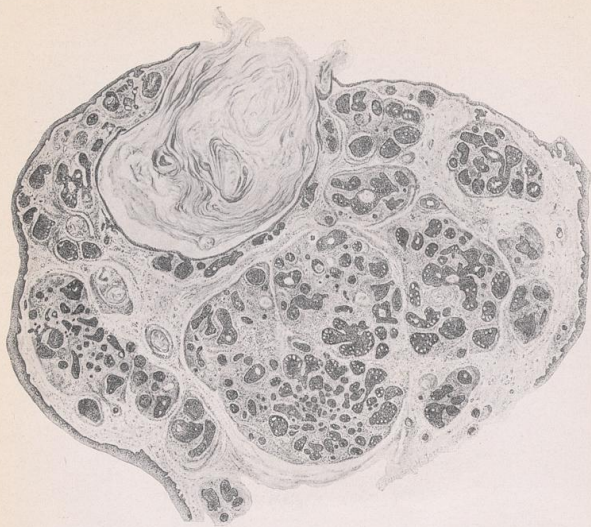

Fig. 13.



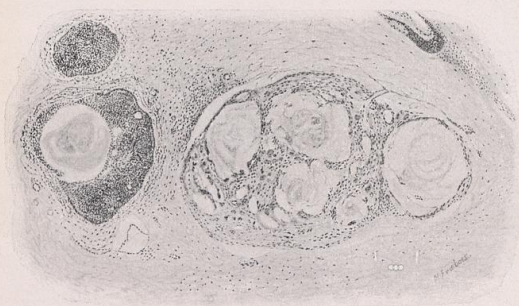

Fig. 14.

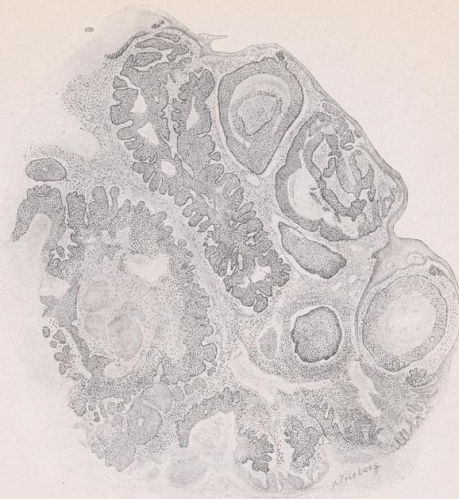

Fig. 15.

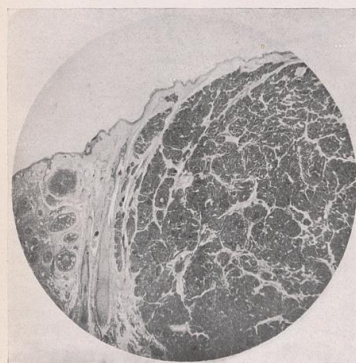

Fig. 16.

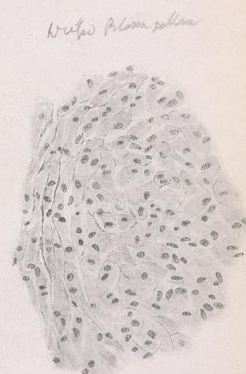

Fig. 17.

Verlag von S. Karger in Berlin.

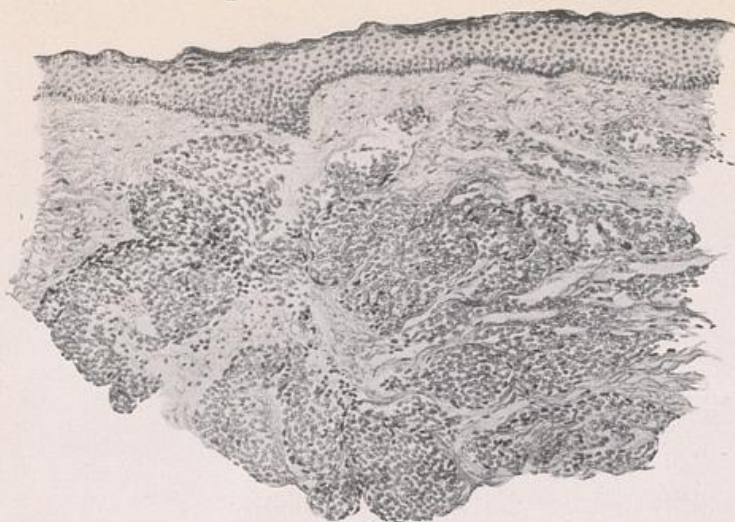

Fig. 22.



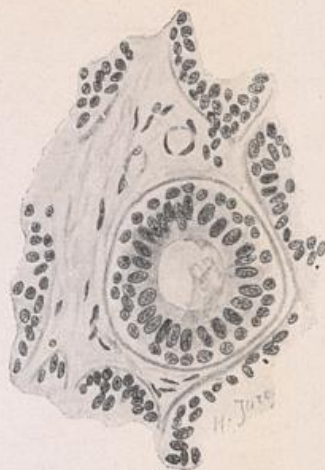

Fig. 19.



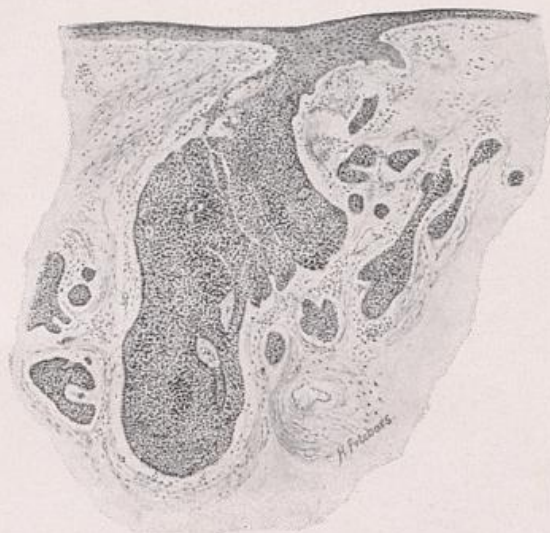

Fig. 21.



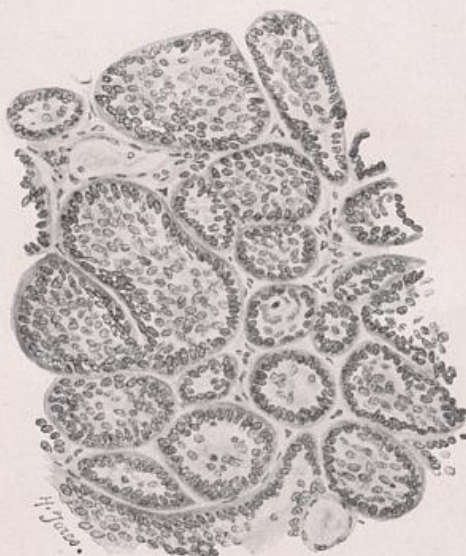

Fig. 18.

Cylindroma



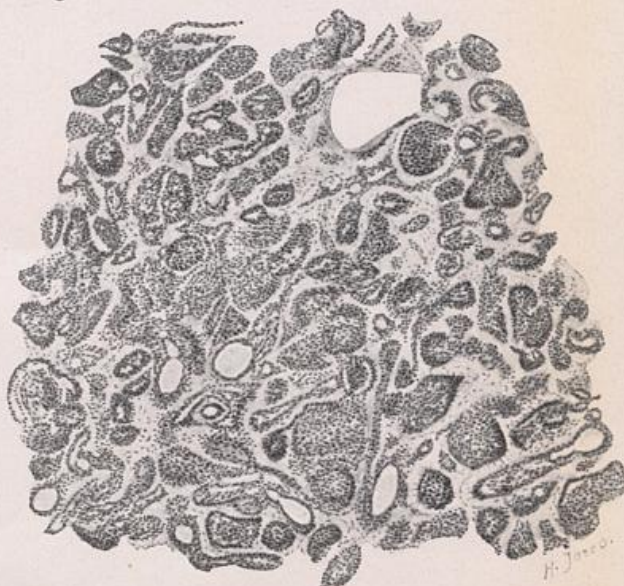

Fig. 20.

Verlag von S. Karger in Berlin.



Part 1

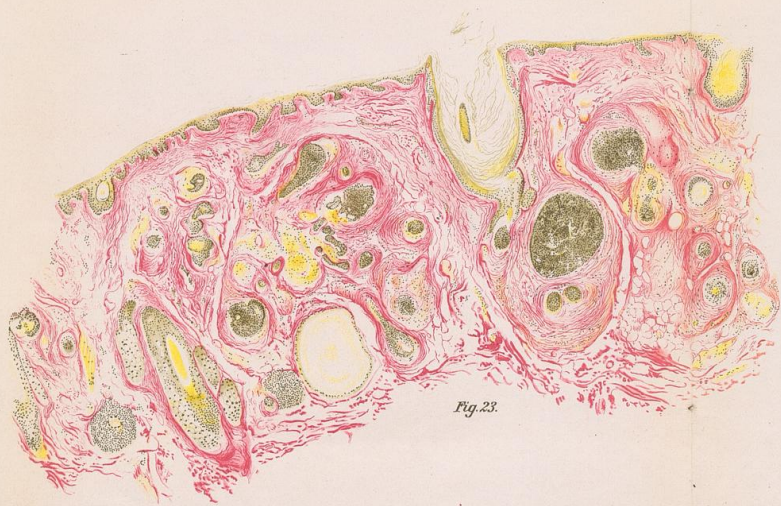

Fig. 23.

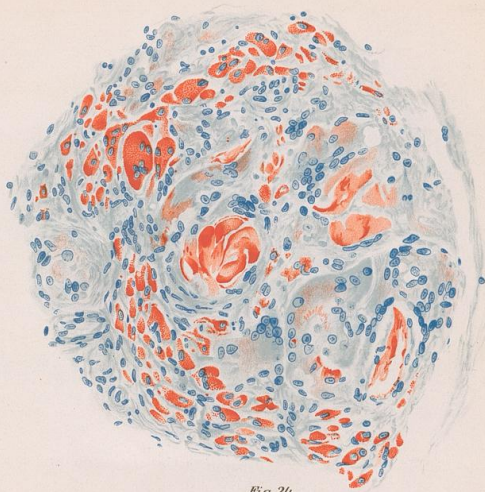

Fig. 24.

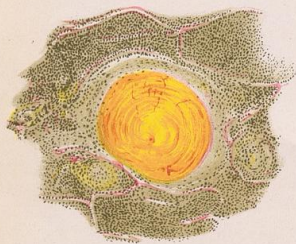

Fig. 25.



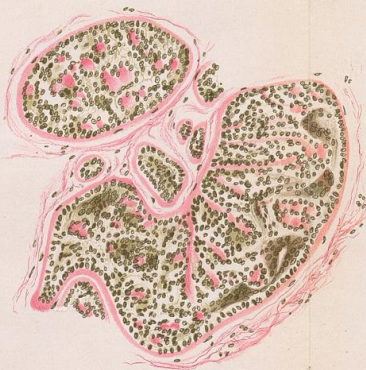

Fig. 26.

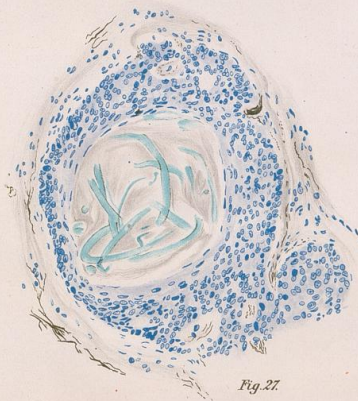

Fig. 27.

THE UNIVERSITY OF CHICAGO
LIBRARY

